Nauka Przyroda Technologie

2013 Tom 7 Zeszyt 4 #67

ISSN 1897-7820 http://www.npt.up-poznan.net Dział: Zootechnika Copyright ©Wydawnictwo Uniwersytetu Przyrodniczego w Poznaniu

MIROSŁAWA KULAWIK, SZYMON GODYNICKI, HIERONIM FRĄCKOWIAK

Institute of Zoology Poznań University of Life Sciences

SCANNING ELECTRON MICROSCOPICAL STUDIES OF DEVELOPING OF VALLATE PAPILLAE IN THE RABBIT (*ORYCTOLAGUS CUNICULUS* F. *DOMESTICA*)^{*}

SKANINGOWE BADANIA MIKROSKOPOWE ROZWOJU BRODAWEK OKOLONYCH U KRÓLIKA (*ORYCTOLAGUS CUNICULUS* F. *DOMESTICA*)

Summary. This study was conducted on 30 tongues of the rabbits (*Oryctolagus cuniculus* f. *domestica*) of both sexes, which were collected at day 18, 20, 22 and 26 of prenatal development (E) and at day 1, 15 and 30 of postnatal life (P). Developmental changes of the rabbit vallate papillae were studied using scanning electron microscopy (SEM). The study showed that the first primordia of vallate papillae were observed at E18. At E20, SEM revealed that primordia of this papillae could be recognized as a circular structures. The furrow of vallate papillae started to form from E22 and finished at P30. After removal the epithelium of the developing vallate papillae were formed by varied in length and shape folds. There were irregular hollows between folds. Around connective tissue core there was a circular depression and elevation. Starting from E26 on the surface of developing papillae exfoliating epithelium cells were observed.

Key words: connective tissue core, morphogenesis, scanning electron microscope, vallate papillae

Introduction

Vallate papillae are one of three types of gustatory papillae found on the rabbit tongue. They were described in adult rabbits by KULAWIK and GODYNICKI (2007). These papillae were examined also in many other animal species, e.g. dog (IWASAKI and

^{*}The work is financially supported by Committee for Scientific Research, grant No. 5 P06 D 01 719.

SAKATA 1985), bat (AZZALI et AL. 1992), rat (IWASAKI et AL. 1997) and in human (JUNG et AL. 2004). There are also animal species with no vallate papillae observed on the tongue, e.g. penguin (KOBAYASHI et AL. 1998) and lizard (IWASAKI 1990).

Numerous studies are devoted to the development of lingual papillae, including also vallate papillae, in sheep (TICHÝ 1992), pig (TICHÝ 1991, 1992), cat (TICHÝ 1993), mouse (AHPIN et AL. 1989, IWASAKI et AL. 1996), rat (IWASAKI et AL. 1997) and in human (WITT and REUTTER 1997). Scientific literature reports results of research on the dynamics of the development of vallate papillae on the rabbit tongue (KULAWIK and GODYNICKI 2008). Moreover, in the recent literature, the authors described the morphogenesis of vallate papillae on the basis of studies in the light microscopy (KULAWIK et AL. 2013). However in the literature there is lack of description of the development of these papillae using scanning electron microscope. Supplementary studies are needed to be conducted in this respect. The present paper describes scanning electron microscopic features of morphogenesis of the vallate papillae in the rabbit (*Oryctolagus cuniculus* f. *domestica*) from 18th day of prenatal development to 30th day of postnatal period.

Material and methods

The material for the analysis consisted of 30 tongues of rabbits (*Oryctolagus cuniculus* f. *domestica*), of both sexes. Tongues for this study were collected on 18^{th} (3 tongues), 20^{th} (3 tongues), 22^{nd} (11 tongues) and 26^{th} (5 tongues) day of prenatal development (E) and 1^{st} (3 tongues), 15^{th} (3 tongues) and 30^{th} (2 tongues) day of postnatal period (P). The age of fetuses was determined on the basis of the CRL value (EVANS and SACK 1973). Studies on animals were conducted with approval by the Local Ethics Committee, permission No. 4/2000.

For observations, using a scanning electron microscopy (SEM), tongues were fixed in the Karnovsky solution (4°C, pH 7.2) for 24 h. Then the tissue samples with the vallate papillae were dehydrated through a graded series of ethanol (30-100%), critical point dried, mounted on aluminum stubs and coated with gold.

For the purpose of observations of the connective tissue core of vallate papillae, some samples after being fixed in the Karnovsky solution were treated in 10% NaOH solution for 14-20 days, at room temperature. The samples were observed at various angles under a scanning electron microscopes Hitachi S-4200 and LEO 435VP.

Results

On the 18th day of prenatal development two primordia of vallate papillae were observed. They were located on the root of the tongue symmetrically, on the both sides in the sagittal plane of the tongue. The surface of the tongue was uneven in places where the primordia were found. Higher magnification showed that some superficial epithelial cells of developing vallate papillae were relatively big (Figs. 1, 2).



Fig. 1. E18: SEM showing body (Bo) and root (Ro) of the tongue with primordia of vallate papillae (arrows), E - epiglotis; scale bar = 300 μ m

Rys. 1. E18: SEM ukazuje trzon (Bo) i korzeń (Ro) języka z zawiązkami brodawek okolonych (strzałki), E – nagłośnia; skala = 300 μm



Fig. 2. E18: Primordium of vallate papilla with some big superficial cells of the epithelium (arrows); scale bar = $20 \ \mu m$

Rys. 2. E18: Zawiązek brodawki okolonej z dużymi komórkami powierzchniowymi nabłonka (strzałki); skala = 20 μm

At E20, SEM revealed that primordia of vallate papillae could be recognised as a circular structures. Primordia of these papillae distinctly were separated from the vicinity. Their surface was covered by nearly flat epithelium (Fig. 3).

At E22, the body of developing vallate papillae was surrounded by longitudinal depressions. It was the first symptom of forming furrows of vallate papillae. On the dorsal surface of papillae, irregular in shape and of different sizes, superficial epithelial cells were observed by the SEM. Some of them had processes, with which were connected. At higher magnification showed that on the superficial cells and on the borders between adjacent cells were scattered microvilli (Figs. 4, 5). After removal, the epithelium of the developing vallate papilla, round connective tissue core was exposed. On the surface of the connective tissue core some pits were visible. The connective tissue core was surrounded by a circural depression (Fig. 6).

At E26, observations using SEM showed that primordia of vallate papillae were covered by the epithelium, which few superficial cells were exfoliating. Developing papillae were round in outline and surrounded by narrow circular depression (Fig. 7). The connective tissue cores of papillae were uneven on the surface. There was a circural hollow around connective tissue core. From its external side there was a discontinuous circural elevation (Fig. 8).

In newborn rabbits (P1), SEM revealed that on the body of vallate papillae there were grooves, so their surfaces were uneven and covered by many exfoliating epithelium cells. On the surface of the tongue, just around examined papillae, was a distinctive unbroken furrow. The furrow of vallate papillae was similar to a narrow fissure (Fig. 9). After removal of the epithelium of vallate papilla, numerous folds of connective tissue

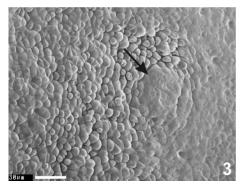

Fig. 3. E20: SEM showing round shaped primordium of vallate papilla (arrow); scale $bar = 30 \ \mu m$

Rys. 3. E20: SEM ukazuje kolisty zawiązek brodawki okolonej (strzałka); skala = $30 \ \mu m$

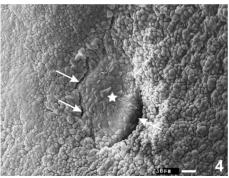

Fig. 4. E22: SEM showing primordium of vallate papilla (star) and longitudinal depressions (arrows); scale bar = $30 \ \mu m$

Rys. 4. E22: SEM ukazuje zawiązek brodawki okolonej (gwiazdka) i podłużne zagłębienia (strzałki); skala = 30 μm

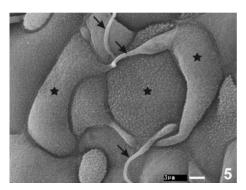

Fig. 5. E22: Irregular in shape superficial cells of primordium of vallate papilla (stars) with projections (arrows); scale bar = $3 \mu m$ Rys. 5. E22: Nieregularnego kształtu komórki

powierzchniowe zawiązka brodawki okolonej (gwiazdki) z wyrostkami (strzałki); skala = 3 μm

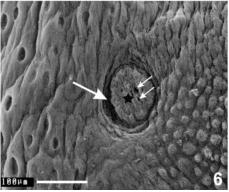

Fig. 6. E22: Connective tissue core of developing vallate papilla (star) with pits on the surface (small arrows) and circular depression (big arrow); scale bar = $100 \mu m$

Rys. 6. E22: Zrąb łącznotkankowy rozwijającej się brodawki okolonej (gwiazdka) z dołkami na powierzchni (małe strzałki) i kolistym zagłębieniem (duża strzałka); skala = 100 μm

core were exposed. The folds were of different shapes. Between them there were some irregular depressions. Around the connective tissue core there was a hollow. On the bottom of the hollow there were numerous orifices. There was also a circural elevation around this hollow. In contrast to the previous stage of development, the circural elevation was unbroken (Fig. 10).



primordium of vallate papilla (star), surround- ing vallate papilla (star), surrounded by circued by narrow circular depression (big arrow), lar depression (white arrow) and circular elesmall arrows indicate exfoliating epithelial vation (black arrow); scale bar = $100 \,\mu$ m cells; scale bar = $50 \ \mu m$

Rvs. 7. E26: SEM ukazuje kolisty w zarvsje cej sje brodawki okolonej (gwjazdka), otoczozawiązek brodawki okolonej (gwiazdka), oto- ny przez koliste zagłębienie (biała strzałka) czony przez waskie koliste zagłebienie (duża i koliste wzniesienie (czarna strzałka); skala = strzałka), małe strzałki wskazują złuszczające 100 µm się komórki nabłonkowe; skala = $50 \,\mu m$

Fig. 7. E26: SEM showing round in outline Fig. 8. E26: Connective tissue core of develop-Rys. 8. E26: Zrąb łacznotkankowy rozwijaja-

At postnatal 15thday, each round shaped vallate papilla was surrounded by the narrow furrow of the papilla. There was also visible an outer wall of the papilla. Higher magnification showed that on the dorsal surface of vallate papillae the superficial epithelium cells were exfoliating. There were taste pores on the surface of papillae (Fig. 11). Connective tissue core of papillae was similar to the one which was observed in P1.

SEM observations showed that at P30, the surface of vallate papillae was very much grooved with single outgrowths on it. The furrow of each vallate papilla did not resemble the narrow fissure as in the previous periods. It was wide and separated the body of papilla from the outer wall of papilla. SEM revealed that the outer wall of some vallate papillae was not visible. This was because it was connected with the surface of the tongue with no distinct border. At higher magnification showed taste pores in the epithelium covering dorsal surface of vallate papillae (Fig. 12). The connective tissue core of vallate papillae had many of different shapes folds. Between the folds there were hollows, similary to earlier periods. The connective tissue core was surrounded by circular depression and elevation.

In these studies there were no differences in sex and ontogenic in the morphogenesis of vallate papillae of the rabbit tongue.

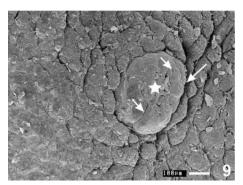

Fig. 9. P1: SEM showing an uneven surface of vallate papilla (star) with grooves (small arrows) surrounded by narrow fissure (big arrow); scale bar = $100 \ \mu m$

Rys. 9. P1: SEM ukazuje nierówną powierzchnię brodawki okolonej (gwiazdka) z bruzdami (małe strzałki) otoczoną przez waską szczelinę (duża strzałka); skala = 100 µm



Fig. 10. P1: Connective tissue core of vallate papilla with folds (small black arrows) and hollows (small white arrows), surrounded by round in outline depression (big black arrow) and elevation (big white arrow). At the bottom of depression there are orifices (white arrow-heads); scale bar = 300μ m

Rys. 10. P1: Zrąb łącznotkankowy brodawki okolonej z fałdami (małe czarne strzałki) i dołkami (małe białe strzałki), otoczony przez koliste w zarysie zagłębienie (duża czarna strzałka) i wzniesienie (duża biała strzałka). Na dnie zagłębienia znajdują się dołki (białe groty); skala = 300 μm

Discussion

It was shown in the investigation using SEM that as early as on the 18th day of prenatal development in the rabbit, the tongue was formed from its primordia. At that time the symptoms of the formation of vallate papillae were also observed. Their shape and structure were different from those described previously in adult rabbits (KULAWIK and GODYNICKI 2007). In the rabbit primordia of vallate papillae appear simultaneously. However in humans, one central primordium of a vallate papilla appears first, then the next ones (WITT and REUTTER 1997).

Two developing vallate papillae of the rabbit were located simetrically on the root of the tongue. For comparison, in the hamster (MILLER and SMITH 1988), mouse (,AHPIN et AL. 1989, IWASAKI et AL. 1996) and rat (IWASAKI et AL. 1997) only one vallate papilla was found on the tongue. This papilla was located in the middle of the posterior part of the tongue.

Starting from E22, the developing vallate papillae in the rabbit changes significantly. On the surface of the body of each primordium of papilla there were cells of irregular shapes, which cell processes formed intercellular connections. In other authors publications (IWASAKI et AL. 1996, 1997, WITT and REUTTER 1997, ELNASHARTY et AL. 2013)

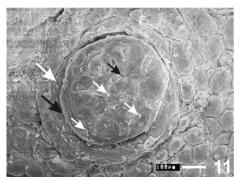

(big white arrow) and furrow (big black arrow) (black arrow) and wide furrow (white arrow) of papilla. On the grooved dorsal surface of papilla SEM showing taste pores (small black arrow) and exfoliating epithelial cells (small white arrows); scale bar = $100 \,\mu m$

(duża biała strzałka) i rowkiem (duża czarna strzałka) brodawki. SEM ukazuje wyrostki strzałka) brodawki. Na pobrużdzonej po- (białe groty) i bruzdy (czarne groty); skala = wierzchni grzbietowej brodawki SEM ukazuje 100 um pory smakowe (mała czarna strzałka) i złuszczajace się komórki nabłonkowe (małe białe strzałki); skala = 100 µm

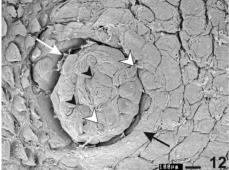

Fig. 11. P15: The vallate papilla with a wall Fig. 12. P30: The vallate papilla with a wall of papilla. SEM showing projections (white arrowheads) and grooves (black arrowheads); scale bar = $100 \,\mu m$

Rys. 12. P30: Brodawka okolona z wałem Rys. 11. P15: Brodawka okolona z wałem (czarna strzałka) i szerokim rowkiem (biała

there was no information about similar research results. This might suggest that the connections are for intercellular communication during the development of vallate papillae. It is known that the morphogenesis of papillae is a complicated process, in which hormones play a big role as well as interaction between the epithelium and the mesenchymal tissue, as it was indicated by MACKENZIE (1984) and SANDERS (1988). Development of taste buds and taste papillae on the tongue depends on sensory nerves (AHPIN et AL. 1989, FARBMAN and MBIENE 1991). It was also confirmed experimentally by denervation of taste papillae (GANCHROW and GANCHROW 1989, NAKASHIMA et AL. 1990).

Vallate papillae observed in the rabbit in all developmental stages were round in contour. The similar shape of papillae was observed in the bat (AZZALI et AL. 1992) and formosan serow (ATOJI et AL. 1998). In contrast in mouse (IWASAKI et AL. 1996), rat (IWASAKI et AL. 1997), blind mole rat (KILINC et AL. 2010) and dasypus hybridus (CIUCCIO et AL. 2010), the vallate papillae found on the tongues were oval in shape. AGUNGPRIYONO et AL. (1995) revealed on the tongue of lesser mouse deer, only in one individual two types of papillae; elongated and round-shaped types.

This investigations showed that the primordia of vallate papillae can be observed as early as at E18. Similar results were demonstrated in the work by ELNASHARTY et AL. (2013). Vallate papillae of the rabbit tongue changed their structure and the shape in the analysed periods of pre- and postnatal development. At P30, the vallate papillae were similar to those observed in adult rabbit, which were described by KULAWIK and GO-DYNICKI (2007).

The architecture of the connective tissue core of vallate papillae is different depending on species. This can be the reason why many authors conduct their research on connective tissue core of papillae using NaOH maceration method (WATANABE et AL. 1997, MARTINEZ et AL. 2000, KOBAYASHI et AL. 2004).

In summary, the present report first describes by SEM, that development of vallate papillae in rabbits is a long and complicated process which lasts in prenatal and postnatal periods.

Conclusions

1. The primordia of vallate papillae can be observed as early as at E18.

2. The furrow of vallate papillae started to form at E22.

3. The connective tissue core of vallate papillae was observed from E22.

4. Starting from P1, connective tissue core consisted of folds and hollows surrounded by circular depressions and elevation.

References

- AGUNGPRIYONO S., YAMADA J., KITAMURA N., NISA C., SIGIT K., YAMAMOTO Y., 1995. Morphology of the dorsal lingual papillae in the lesser mouse deer, *Tragulus javanicus*. J. Anat. 187: 635-640.
- AHPIN P., ELLIS S., ARNOTT C., KAUFMAN H., 1989. Prenatal development and innervation of the circumvallate papilla in the mouse. J. Anat. 162: 33-42.
- ATOJI Y., YAMAMOTO Y., SUZUKI Y., 1998. Morphology of the tongue of a male formosan serow (*Capricornis crispus swinhoei*). Anat. Histol. Embryol. 27: 17-19.
- AZZALI G., GABBI C., GRANDI D., ARCANI M.L., 1992. Comparative anatomical and ultrastructural features of the sensory papillae in the tongue of hibernating bats. Arch. Ital. Anat. Embriol. 97: 141-155.
- CIUCCIO M., ESTECONDO S., CASANAVE E.B., 2010. Scanning electron microscopy of the dorsal surface of the tongue of *Dasypus hybridus* (Mammalia, Xenarthra, Dasypodidae). Int. J. Morphol. 28: 379-384.
- ELNASHARTY M., EL SHARABY A., NOR-EL-DIN A., 2013. Histogenesis of rabbit vallate papillae. World Acad. Sci. Eng. Technol. 76: 509-516.
- EVANS H.E., SACK W.O., 1973. Prenatal development of domestic and laboratory mammals: growth curves, external features and selected references. Anat. Histol. Embryol. 2: 11-45.
- FARBMAN A.I., MBIENE J.P., 1991. Early development and innervation of taste bud-bearing papillae on the rat tongue. J. Comp. Neurol. 304: 172-186.
- GANCHROW J.R., GANCHROW D., 1989. Long-term effects of gustatory neurectomy on fungiform papillae in the young rat. Anat. Rec. 225: 224-231.
- IWASAKI S., 1990. Fine structure of the dorsal lingual epithelium of the lizard, *Gekko japonicus* (Lacertilia, Gekkonidae). Am. J. Anat. 187: 12-20.
- IWASAKI S., SAKATA K., 1985. Scanning electron microscopy of the lingual dorsal surface of the beagle dog. Okajimas Folia Anat. Jpn. 62: 1-14.

- IWASAKI S., YOSHIZAWA H., KAWAHARA I., 1996. Study by scanning electron microscopy of the morphogenesis of three types of lingual papilla in the mouse. Acta Anat. 157: 41-52.
- IWASAKI S., YOSHIZAWA H., KAWAHARA I., 1997. Study by scanning electron microscopy of the morphogenesis of three types of lingual papilla in the rat. Anat. Rec. 247: 528-541.
- JUNG H.S., AKITA K., KIM J.Y., 2004. Spacing patterns on tongue surface-gustatory papilla. Int. J. Dev. Biol. 48: 157-161.
- KILINC M., ERDOGAN S., KETANI S., KETANI M.A., 2010. Morphological study by scanning electron microscopy of the lingual papillae in the middle east blind mole rat (*Spalax ehrenbergi*, Nehring, 1898). Anat. Histol. Embryol. 39: 509-515.
- KOBAYASHI K., KUMAKURA M., YOSHIMURA K., INATOMI M., ASAMI T., 1998. Fine structure of the tongue and lingual papillae of the penguin. Arch. Hist. Cytol. 61: 37-46.
- KOBAYASHI K., KUMAKURA M., YOSHIMURA K., TAKAHASHI M., ZENG J.H., KAGEYAMA I., KOBA-YASHI K., HAMA N., 2004. Comparative morphological studies on the stereo structure of the lingual papillae of selected primates using scanning electron microscopy. Ann. Anat. 186: 525-530.
- KULAWIK M., GODYNICKI SZ., 2007. Vallate papillae in the domestic rabbit (*Oryctolagus cuniculus* f. *domestica*). Pol. J. Vet. Sci. 10: 47-50.
- KULAWIK M., GODYNICKI SZ., 2008. Development dynamics of vallate papillae in the rabbit (*Oryctolagus cuniculus* f. *domestica*). Acta Sci Pol. Med. Vet. 7, 1: 3-9.
- KULAWIK M., GODYNICKI SZ., FRĄCKOWIAK H., 2013. Light microscopic observations of vallate papillae in prenatal and postnatal periods of rabbit (*Oryctolagus cuniculus* f. *domestica*). Electr. J. Pol. Agric. Univ. Ser. Anim. Husb. 16, 3, #02.
- MACKENZIE I.C., 1984. Epithelial-connective tissue relationships and the development and maintenance of structure. In: The structure and function of oral mucosa. Eds. J. Meyer, C.A. Squier, S.J. Gerson. Pergamon, Oxford: 119-139.
- MARTINEZ M., MARTINEZ F.E., PINHEIRO P.F.F., ALMEIDA C.C.D., SAGATELLI T.M., WATANABE I.I.S., 2000. Scanning electron microscopic study of the tongue of chinchilla (*Chinchila laniger*). Rev. Chil. Anat. 18, 1: 53-59.
- MILLER I.J., SMITH D.V., 1988. Proliferation of taste buds in the foliate and vallate papillae of postnatal hamsters. Growth. Dev. Aging 52: 123-131.
- NAKASHIMA T., TOYOSHIMA K., SHIMAMURA A., YAMADA N., 1990. Morphological changes of taste buds and fungiform papillae following long-term neurectomy. Brain Res. 533: 321-323.
- SANDERS E.J., 1988. The role of epithelial-mesenchymal cell interactions in developmental processes. Biochem. Cell Biol. 66: 530-540.
- TICHÝ F., 1991. The morphogenesis of circumvallate papillae and the differentiation of taste buds in the porcine foetus from day 76 till birth and in the adult pig. Acta Vet. Brno 60: 307-315.
- TICHÝ F., 1992. The morphogenesis of selected lingual papillae in ovine and porcine foetuses observed by scanning electron microscopy. Acta Vet. Brno 61: 3-10.
- TICHÝ F., 1993. The perinatal morphogenesis of selected lingual papillae in the domestic cat observed by scanning electron microscopy. Acta. Vet. Brno 62: 121-126.
- WATANABE I., UTIYAMA C., KOGA L.Y., MOTOYAMA A.A., KOBAYASHI K., LOPES R.A., KÖNIG B. JR., 1997. Scanning electron microscopy study of the interface epithelium-connective tissue surface of the lingual mucosa in *Calomys callosus*. Ann. Anat. 179: 45-48.
- WITT M., REUTTER K., 1997. Scanning electron microscopical studies of developing gustatory papillae in humans. Chem. Senses 22: 601-612.

SKANINGOWE BADANIA MIKROSKOPOWE ROZWOJU BRODAWEK OKOLONYCH U KRÓLIKA (*ORYCTOLAGUS CUNICULUS* F. *DOMESTICA*)

Streszczenie. Badania prowadzono na 30 językach królików (*Oryctolagus cuniculus* f. *domestica*) obu płci, które pobrano w 18., 20., 22. i 26. dniu rozwoju płodowego (E) oraz w 1., 15. i 30. dniu życia postnatalnego (P). Zmiany rozwojowe brodawek okolonych badano, używając skaningowego mikroskopu elektronowego (SEM). Pierwsze zawiązki brodawek okolonych obserwowano w E18. W E20 SEM wykazał, że zawiązki tych brodawek były możliwe do rozpoznania jako struktury koliste. Rowek brodawek okolonych zaczął się formować w E22 i zakończył w P30. Po usunięciu nabłonka z rozwijających się brodawek okolonych ujawnił się okrągły zrąb łącznotkankowy. Od P1 zrąb łącznotkankowy tych brodawek był uformowany przez różnej długości i różnego kształtu fałdy. Pomiędzy fałdami znajdowały się nieregularne zagłębienia. Dookoła zrębu łącznotkankowego znajdowało się koliste zagłębienie i wzniesienie. Począwszy od E26 na powierzchni rozwijających się brodawek obserwowano złuszczające się komórki nabłonkowe.

Słowa kluczowe: zrąb łącznotkankowy, morfogeneza, mikroskop elektronowy skaningowy, brodawki okolone

Corresponding address – Adres do korespondencji: Mirosława Kulawik, Instytut Zoologii, Uniwersytet Przyrodniczy w Poznaniu, ul. Wojska Polskiego 71 C, 60-625 Poznań, Poland, e-mail: kulawik@up.poznan.pl

Accepted for publication – Zaakceptowano do opublikowania: 7.11.2013

For citation – Do cytowania:

Kulawik M., Godynicki Sz., Frąckowiak H., 2013. Scanning electron microscopical studies of developing of vallate papillae in the rabbit (Oryctolagus cuniculus f. domestica). Nauka Przyr. Technol. 7, 4, #67.